Answers to Ophthalmic Quiz - 1



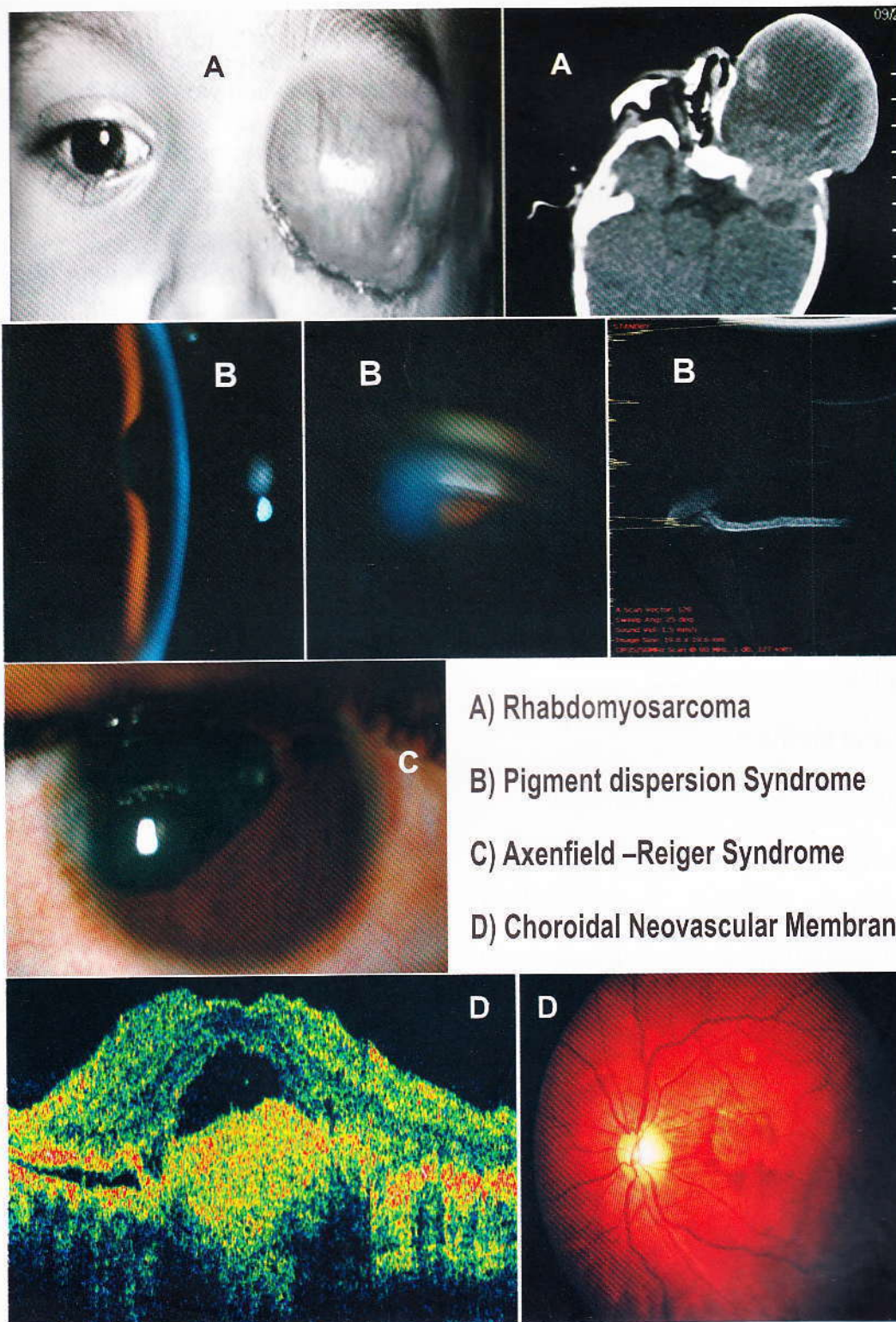

- A) Rhabdomyosarcoma
- B) Pigment dispersion Syndrome
- C) Axenfield -Reiger Syndrome
- D) Choroidal Neovascular Membrane

THE LUCKY WINNER FOR THIS QUIZ IS G-105, DR. MAUSAM GUPTA, ALIGARH. HE WOULD RECEIVE A CERTIFICATE FROM OUR SOCIETY AND A GIFT FROM TRINETRA, KAMLA NAGAR, AGRA.